

## AMERICAN SOCIETY OF EMERGENCY RADIOLOGY - CASE OF THE DAY

INTRODUCTION

Eliot S. Ku MD, University of New Mexico and Charles Westin MD, Direct Radiology

CASE IMAGES

ADDITIONAL IMAGES

ATV collision with neck pain





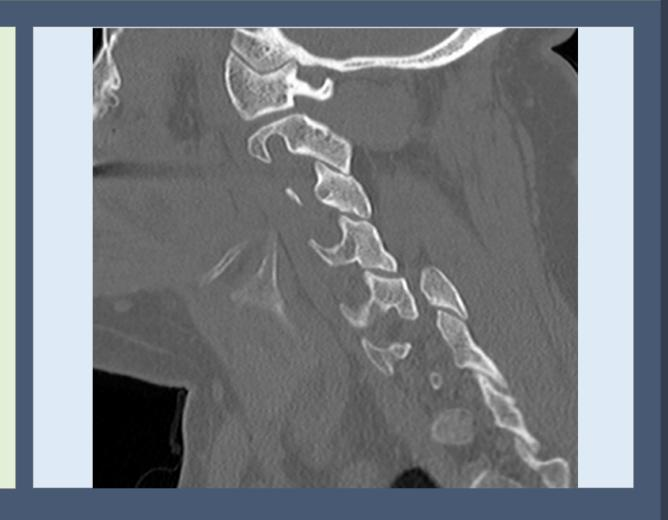

## AMERICAN SOCIETY OF EMERGENCY RADIOLOGY - CASE OF THE DAY

INTRODUCTION

## Sagittal CT of the cervical spine

CASE IMAGES

ADDITIONAL IMAGES





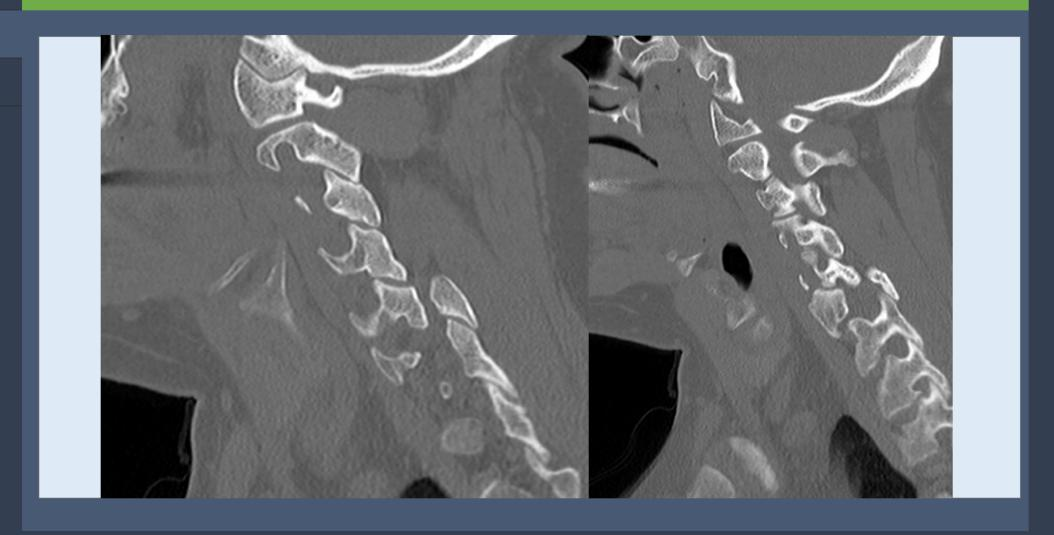

## AMERICAN SOCIETY OF EMERGENCY RADIOLOGY - CASE OF THE DAY

INTRODUCTION

Axial CT of the cervical spine

CASE IMAGES

ADDITIONAL IMAGES



